"DETECTION OF PREMATURE RUPTURE OF THE AMNIOTIC MEMBRANE"



Rosann Kaylor et al. Serial No. 10/736,662

Case # 18,264

Group Art Unit: 3736



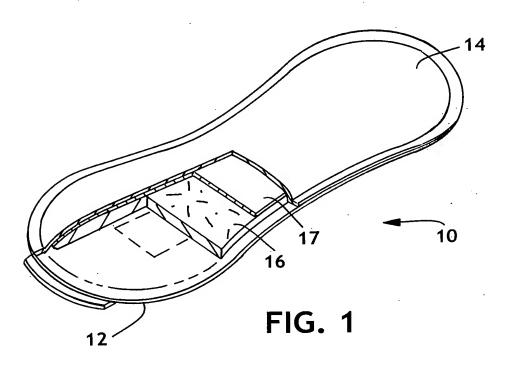

FIG. 2

Rosann Kaylor et al. Serial No. 10/736,662

Case # 18,264

Group Art Unit: 3736

